

Original Article

Cyanotic nephropathy and use of non-ionic contrast agents during cardiac catheterization in patients with cyanotic congenital heart disease

Sven Dittrich, Katrin Kurschat, Ingo Dähnert, Michael Vogel, Christian Müller,* Peter E. Lange

*Deutsches Herzzentrum Berlin and *Departement of Clinical Chemistry and Biochemistry, Charité, Campus Virchow – Clinics, Humboldt University, Berlin, Germany*

Abstract *Background:* Chronic cyanosis with its associated rheologic changes is a known risk factor for glomerular nephropathy. Therefore, contrast-induced nephrotoxicity should be an important consideration for angiographers comparable to diabetics. On the other hand, progressions in diagnostic and interventional techniques have led to expanded indications and a more widespread use of x-ray contrast agents. The aim of this study was to investigate the risk of contrast-induced nephropathy in the small group of patients with cyanotic heart disease prior to surgical repair. *Methods:* We investigated 23 cyanotic patients with an oxygen saturation of 82 (50–92) %, age 25 (5–63) years, and 13 control subjects with atrial septal defect, age 37 (20–66) years. Blood viscosity was measured before and after cardiac catheterization. Renal damage was evaluated by selective analysis of urinary proteins and enzymes. *Results:* Before cardiac catheterization, 48 % of the cyanotic patients had a moderate glomerulopathy. Cardiac catheterization was performed with 3.0 (1.2 – 6.8) mls/kg non ionic contrast medium. Only one of the 23 patients (4.3 %) with normal urinary analysis before cardiac catheterization showed renal damage, which involved tubular and glomerular function. Elevated blood viscosity in cyanotic patients was slightly reduced by the contrast. None of the acyanotic controls had contrast-induced nephropathy. *Conclusions:* The use of non-ionic contrast medium does not worsen cyanotic glomerulopathy. This finding may be due to the reduction of blood viscosity by the application of the contrast medium. The finding of contrast-induced nephropathy in one patient underlines the importance of monitoring renal function after cardiac catheterization.

Keywords: cardiac catheterization, cyanotic congenital heart disease, renal failure, blood viscosity, contrast-induced nephrotoxicity

NEPHROPATHY HAS LONG BEEN RECOGNIZED as a potential complication of chronic cyanotic congenital heart disease.¹ Recent studies with a selective and discriminating urinary analysis have revealed glomerular lesions to be the prominent feature of renal disease, although there may be a mild accompanying tubular dysfunction.^{2–4} An increased hematocrit was postulated to be involved in the pathogenesis of the renal damage in chronic cyanotic patients.^{2–3}

Contrast-induced nephrotoxicity is a common concern among angiographers in groups of patients like diabetics, who are known to be at increased risk. The causes of contrast-induced nephrotoxicity are not well understood. The identification and preparation of patients at risk are important.⁵

On the other hand, progression in diagnostic and interventional techniques has led to expanded indications and a more widespread use of x-ray contrast agents. Because of this, we investigated the risk of contrast-induced nephropathy in the small group of patients with cyanotic congenital heart disease prior to surgical repair.

Correspondence to: Dr. Sven Dittrich, Deutsches Herzzentrum Berlin, Abteilung Angeborene Herzfehler/Kinderkardiologie, Augustenburger Platz 1, Berlin, Germany. Tel: +49-30-4593-2800; Fax +49-30-4593-2900; E-mail: svsdittr@aol.com

Patients and methods

Patient selection

We studied 23 consecutive patients with cyanotic congenital heart disease older than 5 years of age, who presented to our hospital for cardiac catheterization between May 1998 to March 1999. Patients with congenital renal abnormalities (n=1), a history of endocarditis (n=1) or diabetes (n=2) were excluded from the investigation. The control group comprised 13 acyanotic patients with atrial septal defect (Table 1). The study protocol was approved by the Ethics Committee of the Humboldt University, Berlin. Patients, and parents of patients younger than 18 years, gave informed consent to participate in this study.

Evaluation of renal function

Renal function was evaluated by analysis of proteins and enzymes analysis in spontaneously voided samples of urine taken before and 24 hours after cardiac catheterization. Protein- and albuminuria, as well as the appearance of the high molecular proteins transferrin and immunoglobuline G in the urine, gave evidence for glomerular lesions. Presence of α_1 -microglobulinuria, and increased activity of the N-acetyl- β -D-glucosaminidase, indicated tubular damage. Serum creatinine and urea were analyzed by a Hitachi 917[®]-analyzer with commercial test kits (Boehringer, Mannheim,

Germany). Urinary total protein, albumin, α_1 -microglobulin, transferrin, immunoglobuline G and the activity of the N-acetyl- β -D-glucosaminidase were analyzed and expressed as ratios relative to creatinine as previously described.²

Cardiac catheterization

Cardiac catheterization was performed after overnight fasting. If the procedure did not take place in the early morning, patients received 500 or 1000 mls of intravenous isotonic electrolyte solution prior to the investigation. Angiography was performed using the monomeric non-ionic contrast medium iopromide (Ultravist 370[®], Schering, Berlin, Germany).

Probe schedule

A first blood sample, and a specimen of urine, were taken after the overnight fasting prior to cardiac catheterization. A second blood sample was taken at the end of the investigation. A second urine sample was taken 24 hours after the end of catheterization.

Evaluation of blood rheology

Hematocrit, hemoglobin and red cell index were measured using a Coulter counter model Celldyn 3500[®] (Abbott, Illinois, USA). Viscosity was

Table 1. Urine analysis in cyanotic heart disease and ASD-controls before cardiac catheterization

| value | Cyanotic heart disease n = 23 No. of patients with pathological analysis range (mg g ⁻¹ crea) | ASD controls n = 13 No. of patients with pathological analysis range (mg g ⁻¹ crea) | p - |
|--|--|--|--------|
| Total protein (> 150 mg g ⁻¹ crea counted as pathological) | 8 (229 - 3327) | 1 (4220) | 0.0009 |
| Albumin (> 35 mg g ⁻¹ crea counted as pathological) | 11 (41 - 2829) | 1 (2232) | 0.043 |
| [alpha] ₁ -microglobulin (> 16 mg g ⁻¹ crea counted as pathological) | 3 (24.2 - 267.3) | 1 (18.2) | n.s. |
| Transferrin (> 0 mg g ⁻¹ crea counted as pathological) | 10 (0.8 - 242) | 1 (180) | 0.021 |
| Immunoglobulin G (> 0 mg g ⁻¹ crea counted as pathological) | 7 (1.3 - 171) | 1 (42) | 0.034 |
| N-acetyl- β -D- glucosaminidase (> 11 U g ⁻¹ crea counted as pathological) | 2 (15.7 - 18.3) | 0 | 0.04 |

measured using a cone and plate viscosimeter (Wells-Brookfield, Massachusetts, USA) at shear rates of 11.3 s^{-1} and 230 s^{-1} at a temperature of 37°C . Blood samples were anticoagulated with dipotassium EDTA, kept at 8°C , and measured within 5 hours. Viscosity was measured after equilibration with a mineral oil standard (Wells-Brookfield, Massachusetts, USA) on 0.5 ml samples of either whole blood, or plasma obtained after centrifugation for 10 min at 3000g .

Analysis of data

Statistical analysis was performed using the Mann-Whitney-U-test for unpaired samples and Spearman correlation coefficients with the statistical package of social analyses.

Results

The diagnoses of the 23 cyanotic patients are listed in Table 2. Seven of them had previously undergone cardiac surgery, either construction of aortopulmonary shunts or corrective surgery leaving residual defects, which had been performed with cardiopulmonary bypass in 6 cases.

Before catheterization, the serum creatinine was 0.83 ($0.51\text{--}1.31$) mg/dl in the cyanotic and 0.91 ($0.78\text{--}1.45$) mg/dl in the acyanotic groups (n.s.). Serum urea was 31 ($18\text{--}48$) mg/dl versus 25 ($20\text{--}35$) mg/dl ($p=0.048$). In the cyanotic group, 11 of the 23 (48 %) patients had increased albuminuria ($> 35 \text{ mg g}^{-1}\text{crea}$), 8 (35 %) of them with elevated concentration of urinary protein ($> 150 \text{ mg g}^{-1}\text{crea}$). In 3 patients (13 %) there was elevation in the concentration of urinary α_1 -microglobulin ($> 16 \text{ mg g}^{-1}\text{crea}$), and 2 (8.7 %)

patients had elevated urinary activity for N-acetyl- β -D-glucosaminidase ($> 11 \text{ U g}^{-1}\text{crea}$) (Table 1). In the cyanotic patients, the hematocrit, blood and plasma viscosity were all elevated, and mean corpuscular volume and mean corpuscular hemoglobin were decreased compared to acyanotic controls (Table 3). In the cyanotic patients, blood but not plasma viscosity was correlated to hemoglobin, hematocrit and oxygen saturation (Table 4). No correlation was found between age, oxygen saturation, blood- and rheology parameters to the parameters for the urine. In the control group, only one (8 %) patient had a pathologic albuminuria and elevated urinary total protein concentration (Table 1). In all other acyanotic patients, analysis of urine prior to catheterization was normal.

The amount of contrast medium was 3.0 ($1.2\text{--}6.8$) mls/kg in the cyanotic and 0.73 ($0.5\text{--}2.7$) mls/kg in the control group ($p < 0.01$). After cardiac catheterization, the viscosity of whole blood viscosity decreased in 14 of the 23 cyanotic patients from mean 17.2 to 12.9 CPS ($p > 0.05$) (Fig. 1). Plasma viscosity increased in 13 from 23 cyanotic patients from mean 3.47 to 6.75 CPS ($p = \text{n.s.}$) (Fig. 2). Urinary albumin concentration decreased in 2 cyanotic patients with pathological measurements before cardiac catheterization (Fig. 3). The patient with the highest concentration of albumin in the urine was the one with the highest whole-blood viscosity (Fig. 1). The concentration of albumin in the urine increased in 1 cyanotic patient, whose analyses had been non-pathological prior to cardiac catheterization, to pathologic values after cardiac catheterization (Fig. 3). This increase of urinary albumin in this particular patient was associated with an increase in urinary N-acetyl- β -D-glucosaminidase to highly pathologic levels (Fig. 4). In this patient who was aged 13 years and had the diagnosis of tetralogy of Fallot, with an oxygen saturation of 81 %, and hematocrit of 63 %, the exposure to contrast was 4.2 mls/kg . In the other cyanotic patients, urinary N-acetyl- β -D-glucosaminidase was slightly elevated in 2 cases, staying at the same level prior to and after catheterization (Fig. 4). In the control group, none of the patients developed pathological features of urinary analysis (Figs 3, 4).

Discussion

Our data show that the use of non-ionic monomer contrast agent is rarely detrimental to renal function in patients with cyanotic congenital heart

Table 2. Diagnoses of patients with cyanotic congenital heart disease

| Diagnoses | Patient numbers |
|---|-----------------|
| Tetralogy of Fallot or | |
| Double outlet right ventricle with | |
| pulmonary stenosis | 8 |
| Tetralogy of Fallot with pulmonary atresia | 4 |
| Complete transposition with VSD and | |
| pulmonary stenosis | 2 |
| VSD or patent arterial duct with | |
| Eisenmenger syndrome | 3 |
| Double inlet left ventricle with discordant | |
| ventriculo-arterial connection and | |
| pulmonary stenosis | 2 |
| Congenitally corrected transposition with | |
| VSD and pulmonary stenosis | 2 |
| Tricuspid atresia with restrictive VSD | 1 |
| Ebstein's malformation with ASD | 1 |

VSD – ventricular septal defect; ASD – atrial septal defect

Table 3. Viscosity measurements in cyanotic heart disease and ASD-controls before cardiac catheterization

| value | Cyanotic heart disease n=23 median (range) | ASD controls n=13 median (range) | p- |
|---|--|--|--------|
| Oxygen saturation (%) | 82 (50–92) | 99 (90–100) | 0.0001 |
| Whole-blood viscosity 11.3 s ⁻¹ (CPS) | 12.9 (6.31–28.2) | 8.42 (6.58–11.4) | 0.001 |
| Whole-blood viscosity 225 s ⁻¹ (CPS) | 5.4 (3.37–9.95) | 4.44 (3.77–5.44) | 0.004 |
| Plasma viscosity 11.3 s ⁻¹ (CPS) | 2.87 (2.25–7.95) | 2.04 (1.84–4.09) | 0.004 |
| Plasma viscosity 225 s ⁻¹ (CPS) | 1.59 (1.24–2.5) | 1.49 (1.29–1.63) | n.s. |
| Hematocrit (%) | 53.8 (37.8–75.2) | 43.1 (37.6–51) | 0.002 |
| MCV (fl) | 87 (67.7–96.8) | 91.3 (85.9–98.5) | 0.014 |
| MCH (pg) | 28.8 (20.3–32.7) | 30.7 (27.8–34) | 0.007 |
| MCHC (g/dl) | 33.2 (29.4–35.2) | 33.7 (32.3–34.6) | 0.035 |

CPS – Centipoise; MCV – mean corpuscular volume; MCH – mean corpuscular hemoglobin; MCHC – mean corpuscular hematocrit

Table 4. Correlation between hematocrit and oxygen saturation to blood viscosity in cyanotic patients

| | Blood viscosity (CPS) (shear rate 225 s ⁻¹) | Blood viscosity (CPS) (shear rate 11.3 s ⁻¹) |
|-----------------------|--|---|
| Hemoglobin (g/dl) | r = 0.91, p < 0.01 | r = 0.76, p < 0.01 |
| Hematocrit (%) | r = 0.95, p < 0.01 | r = 0.82, p < 0.01 |
| Oxygen saturation (%) | r = -0.67, p < 0.01 | r = -0.75, p < 0.01 |

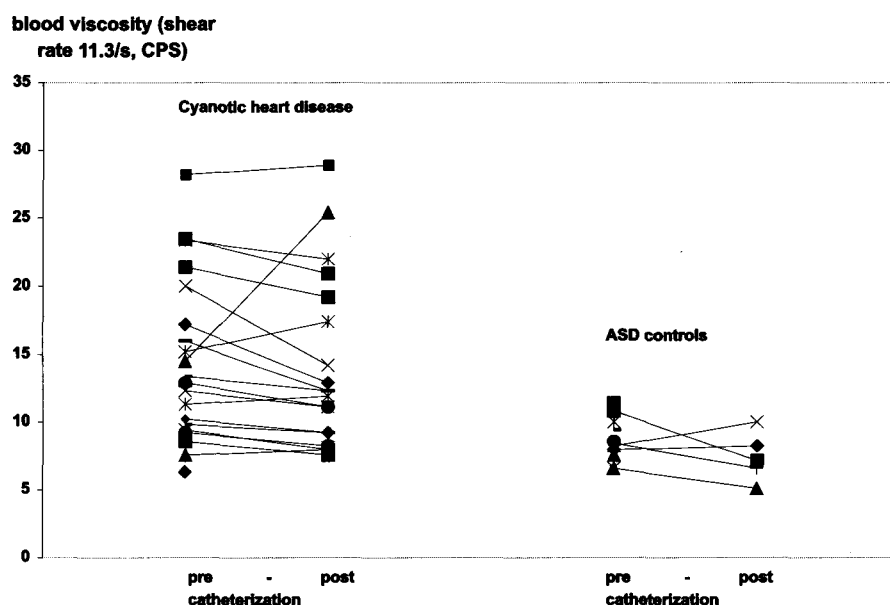

Figure 1.

Whole-blood viscosity pre and post cardiac catheterization: Blood viscosity at shear rate 11.3 s⁻¹, representing arteriolar flow conditions, was elevated in cyanotic patients compared to acyanotic controls ($p = 0.001$). After cardiac catheterization, blood viscosity was slightly reduced in most patients ($p < 0.05$).

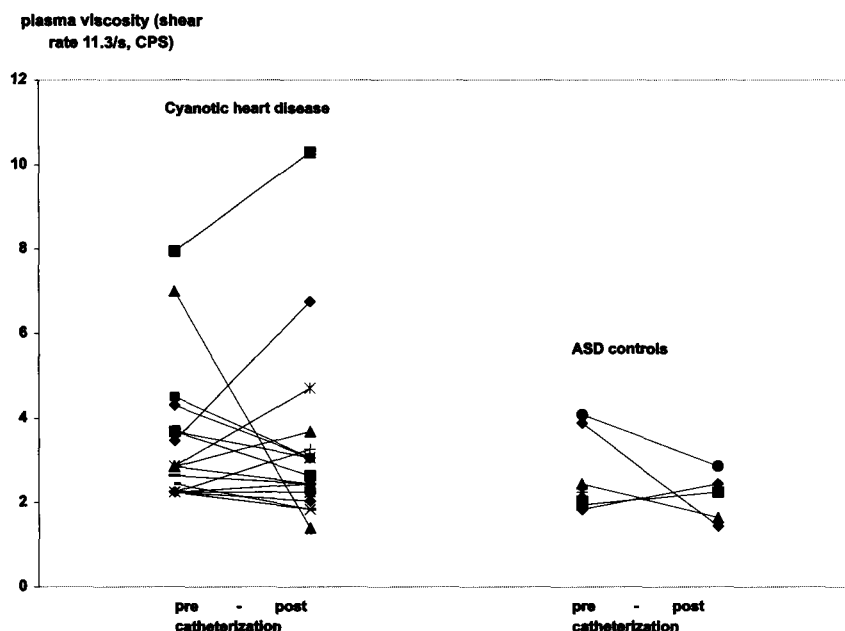

Figure 2.

Plasma viscosity pre and post cardiac catheterization: Plasma viscosity at shear rate 11.3 s^{-1} , representing arteriolar flow conditions, was slightly elevated in cyanotic patients compared to acyanotic controls ($p = 0.004$). After cardiac catheterization, plasma viscosity was changed in both directions in individual patients and did not differ significantly to pre catheterization values.

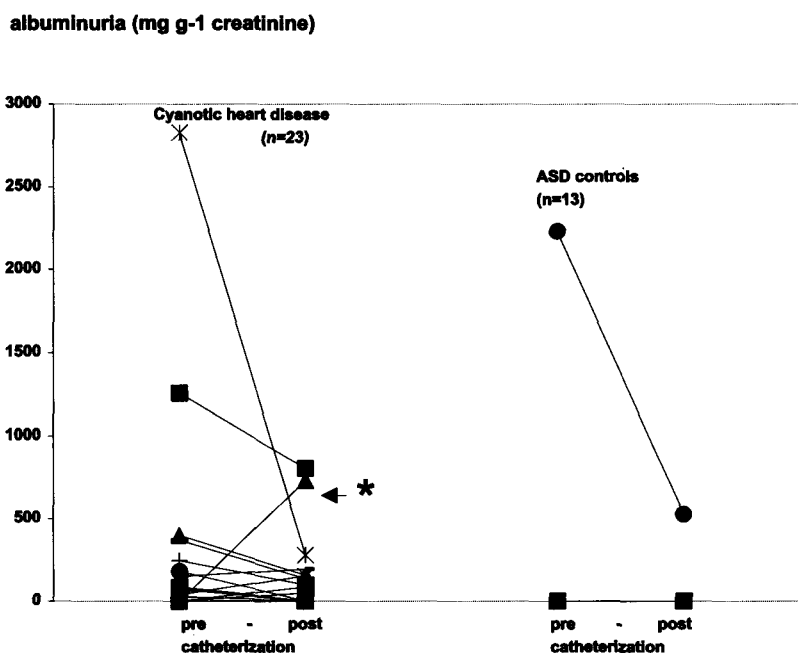

Figure 3.

Urinary albumin concentration pre and post cardiac catheterization: Eleven patients in the cyanotic group and 1 patient in the ASD group had a glomerulopathy with albuminuria $> 35 \text{ mg g}^{-1} \text{ creatinine}$ before catheterization ($p = 0.04$). One cyanotic patient (asterisk) with normal pre catheterization analysis developed albuminuria of $730 \text{ mg g}^{-1} \text{ creatinine}$, associated with renal tubular damage (see asterisk in Fig 4).

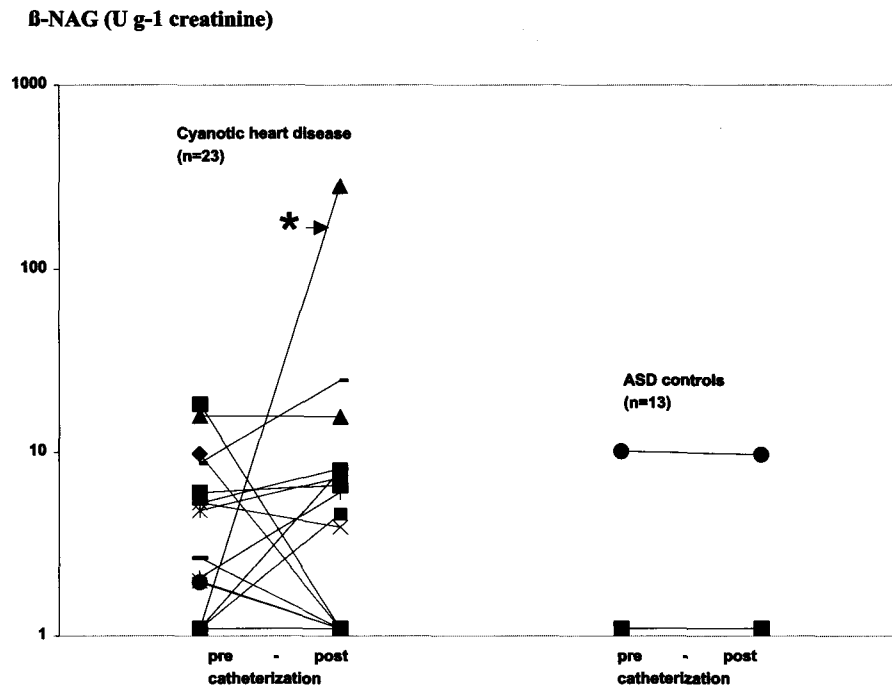

Figure 4.

N-acteyl- β -D-glucosaminidase activity in the urine pre and post cardiac catheterization: Before catheterization, only 2 cyanotic patients showed moderate tubular damage as indicated by slightly elevated N-acteyl- β -D-glucosaminidase (> 11 U g⁻¹ creatinine), thus underlining the primary glomerular character of nephropathy in long standing cyanosis. One patient (asterix) showed contrast induced tubular damage with an increase of the N-acteyl- β -D-glucosaminidase to 280 U g⁻¹ creatinine.

disease, even in those who exhibited moderate glomerular damage (Table 1). In all but one patient, no new glomerular or tubular renal damage could be found after administration of contrast (Figs 3, 4). We used non-ionic contrast agent. The advantages of non-ionic over ionic monomer contrast agents with regards to chemotoxicity and osmotoxicity have been demonstrated before in a number of studies.⁶⁻¹² Although the evidence is inconclusive, radiocontrast-induced nephropathy has been shown to result from an ischemic injury to the medullary portion of the kidney secondary to intense renal vasoconstriction.^{13,14} The low risk found in our patients may be due to a positive effect of the contrast agent on blood viscosity (Fig. 1) which, in turn, improves the properties of arteriolar flow in this special group of patients with erythrocytosis.^{2,3,15} The medullary portion of the kidney is provided by a second capillary bed, which is in series after the glomerular capillaries. To maintain normal blood flow in the peritubular capillaries though the increased resistance to flow of viscous blood in patients with elevated hematocrit, a higher intravascular pressure is required, which results in proteinuria (Table 1).¹⁶ Previous important impairment of renal

function has been found to be a risk factor for renal damage by contrast media.^{5,13,17-19} But, in chronic cyanotic heart disease, only moderate glomerular lesions and only a mild accompanying tubular dysfunction (Table 1)²⁻⁴ are the prominent features of renal impairment.^{2,3} Thus, our results confirm the reported low risk in the use of non-ionic contrast agents.²⁰ In turn, the relatively low irritability of cyanotic patients to radiocontrast induced medullary hypoxia provides further evidence for the glomerular character of cyanotic nephropathy.

Moderate tubular damage appearing in one patient without cyanotic glomerulopathy shows that there is a small, but definite, risk for radiocontrast-induced nephropathy even in patients at low risk who are undergoing elective cardiac catheterization. This can be detected only when very sensitive laboratory tests are employed.²⁰ Our procedure of intravenous fluid substitution if fasting took more than 8 hours may have helped to keep the incidence of radiocontrast-induced nephropathy low, as careful hydration and production of a high flow of urine have been shown the only proven method to minimize the incidence of radiocontrast-induced nephropathy in patients known to be at risk.^{13,21,22}

Limitations of this study

In this retrospective analysis, the amount of the contrast agent used in the control patients was lower, which may have influenced the findings, as changes in rheology or renal function can be influenced by the degree of cyanosis or the dose of contrast agent.^{23–25} Since we did not find a significant increase in renal impairment in our patients, and essentially report a negative effect, the lower dose of contrast is unlikely to have influenced our data.

Conclusions

From our data, we conclude that it is advisable to monitor renal function in patients with cyanotic congenital heart disease who undergo cardiac catheterization, but note that use of non-ionic monomer contrast agents does not generally lead to further impairment of renal function in patients with cyanotic glomerulopathy. Good hydration may help to keep low the risk of radiocontrast-induced nephropathy.

References

1. Spear G. The glomerulus in cyanotic congenital heart disease and primary pulmonary hypertension. *Nephron* 1964;1:238–248.
2. Dittrich S, Haas NA, Bühner C, Müller C, Dähnert I, Lange PE. Renal impairment in patients with long-standing cyanotic congenital heart disease. *Acta Paediatr* 1998;87:949–954.
3. Krull F, Ehrlich JH, Wurster U, Toel U, Rothganger S, Luhmer I. Renal involvement in patients with congenital cyanotic heart disease. *Acta Paediatr Scand* 1991;80:1214–1219.
4. Akita H, Matsuoka S, Kuroda Y. Nephropathy in patients with cyanotic congenital heart disease. *Tokushima J Exp Med* 1993;40:47–53.
5. Tommaso CL. Contrast-induced nephrotoxicity in patients undergoing cardiac catheterization. *Cathet Cardiovasc Diagn* 1994;31:316–321.
6. Carraro M, Malalan F, Antonione R, Stacul F, Cova M, Petz S, Assante M, Grynne B, Haider T, Palma LD, Faccini L. Effects of a dimeric vs a monomeric nonionic contrast medium on renal function in patients with mild to moderate renal insufficiency: a double-blind, randomized clinical trial. *Eur Radiol* 1998;8:144–147.
7. Barrett BJ, Carlisle EJ. Metaanalysis of the relative nephrotoxicity of high- and low-osmolality iodinated contrast media. *Radiology* 1993;188:171–178.
8. Spinler SA, Goldfarb S. Nephrotoxicity of contrast media following cardiac angiography: pathogenesis, clinical course, and preventive measures, including the role of low-osmolality contrast media. *Ann Pharmacother* 1992;26:56–64.
9. Stacul F, Cova M, Assante M, Hougens Grynne B, Haider T. Comparison between the efficacy of dimeric and monomeric non-ionic contrast media (iodixanol vs iopromide) in urography in patients with mild to moderate renal insufficiency. *Br J Radiol* 1998;71:918–922.
10. Rudnick MR, Goldfarb S, Wexler L, Ludbrook PA, Murphy MJ, Halpern EF, Hill JA, Winniford M, Cohen MB, VanFossen DB. Nephrotoxicity of ionic and nonionic contrast media in 1196 patients: a randomized trial. The Iohexol Cooperative Study. *Kidney Int* 1995;47:254–261.
11. Schwab SJ, Hlatky MA, Pieper KS, Davidson CJ, Morris KG, Skelton TN, Bashore TM. Contrast nephrotoxicity: a randomized controlled trial of a nonionic and an ionic radiographic contrast agent. *N Engl J Med* 1989;320:149–153.
12. Almen T. The etiology of contrast medium reactions. *Invest Radiol* 1994;29 Suppl 1:S37–45.
13. Solomon R. Radiocontrast-induced nephropathy. *Semin Nephrol* 1998;18:551–557.
14. Weisberg LS, Kurnik PB, Kurnik BR. Radiocontrast-induced nephropathy in humans: role of renal vasoconstriction. *Kidney Int* 1992;41:1408–1415.
15. Simpson LO. A hypothesis proposing increased blood viscosity as a cause of proteinuria and increased vascular permeability. *Nephron* 1982;31:89–93.
16. Simpson LO. Blood viscosity induced proteinuria. *Nephron* 1984;36:280–281.
17. Laranja SM, Ajzen H, Schor N. Nephrotoxicity of low-osmolality contrast media. *Ren Fail* 1997;19:307–314.
18. Rudnick MR, Berns JS, Cohen RM, Goldfarb S. Contrast media-associated nephrotoxicity. *Semin Nephrol* 1997;17:15–26.
19. Parfrey PS, Barrett BJ. High-osmolality and low-osmolality contrast agents. *N Engl J Med* 1992;327:204–205.
20. Nunez BD, Allon M. Effect of cardiac catheterization on renal function. *Clin Nephrol* 1990;34:263–266.
21. Stevens MA, McCullough PA, Tobin KJ, Speck JP, Westveer DC, Guido-Allen DA, Timmis GC, O'Donnell WW. A prospective randomized trial of prevention measures in patients at high risk for contrast nephropathy: results of the P.R.I.N.C.E. Study. Prevention of Radiocontrast Induced Nephropathy Clinical Evaluation. *J Am Coll Cardiol* 1999;33:403–411.
22. Solomon R, Werner C, Mann D, D'Elia J, Silva P. Effects of saline, mannitol, and furosemide to prevent acute decreases in renal function induced by radiocontrast agents. *N Engl J Med* 1994;331:1416–1420.
23. Cigarroa RG, Lange RA, Williams RH, Hillis LD. Dosing of contrast material to prevent contrast nephropathy in patients with renal disease. *Am J Med* 1989;86:649–652.
24. Lautin EM, Freeman NJ, Schoenfeld AH, Bakal CW, Haramati N, Friedman AC, Lautin JL, Braha S, Kadish EG, Haramati N. Radiocontrast-associated renal dysfunction: a comparison of lower- osmolality and conventional high-osmolality contrast media. *AJR Am J Roentgenol* 1991;157:59–65.
25. Leonardi M. Contrast medium dose and renal failure. *Radiology* 1998;207:832–833.